



OPHTHALMOLOGY

IVC New Graduate academy
Timknott@rowevetgroup.com
07782219868

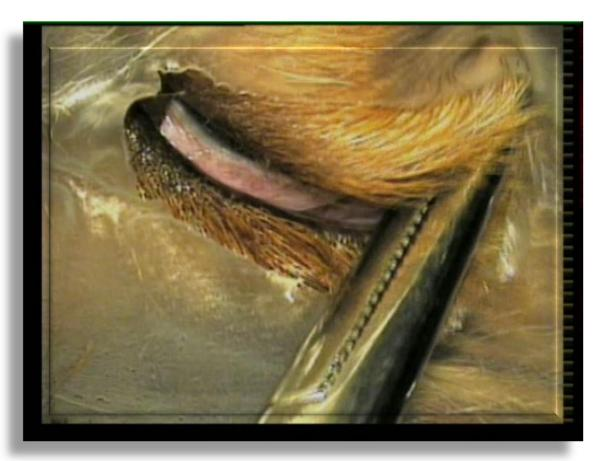



Before we start

iPhone users:

Camera + 2 (LateniteSoft) (£2.99) or Procamera (£5.99)

Android users:

DSLR Camera (Shael) free

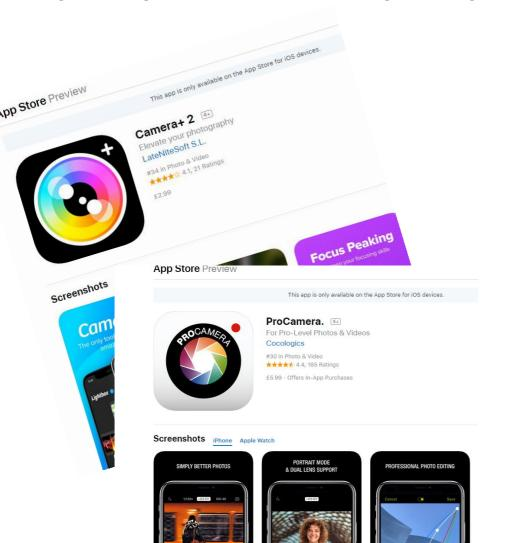

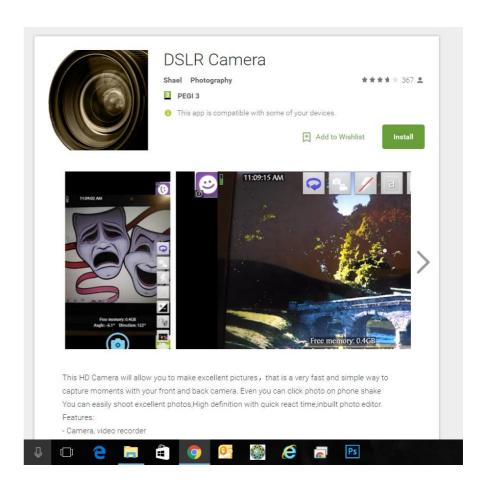

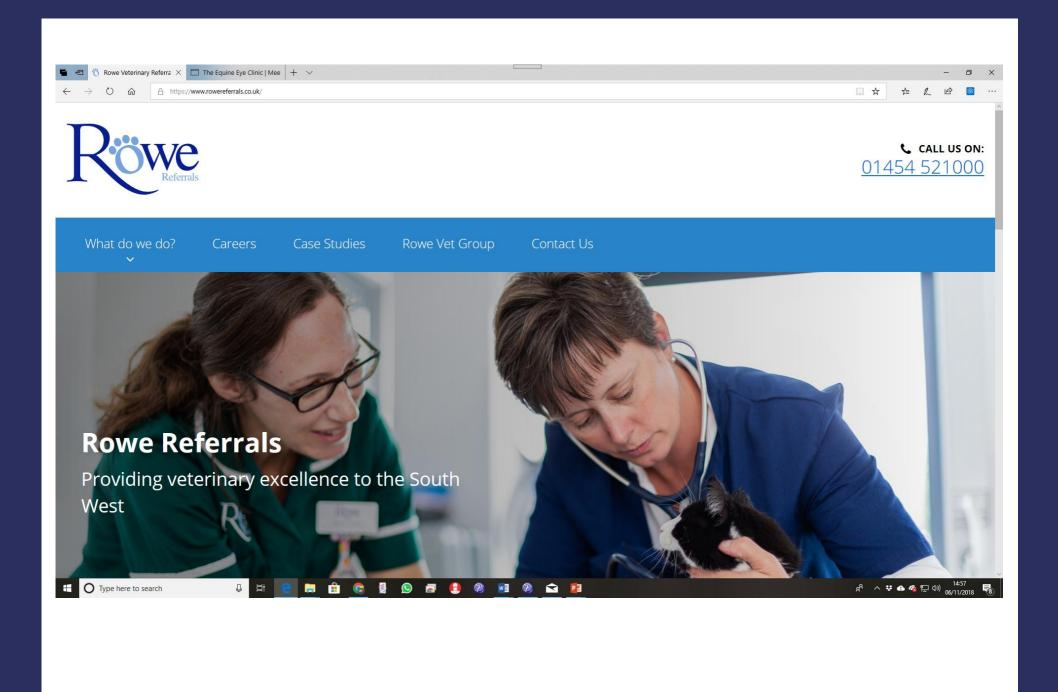

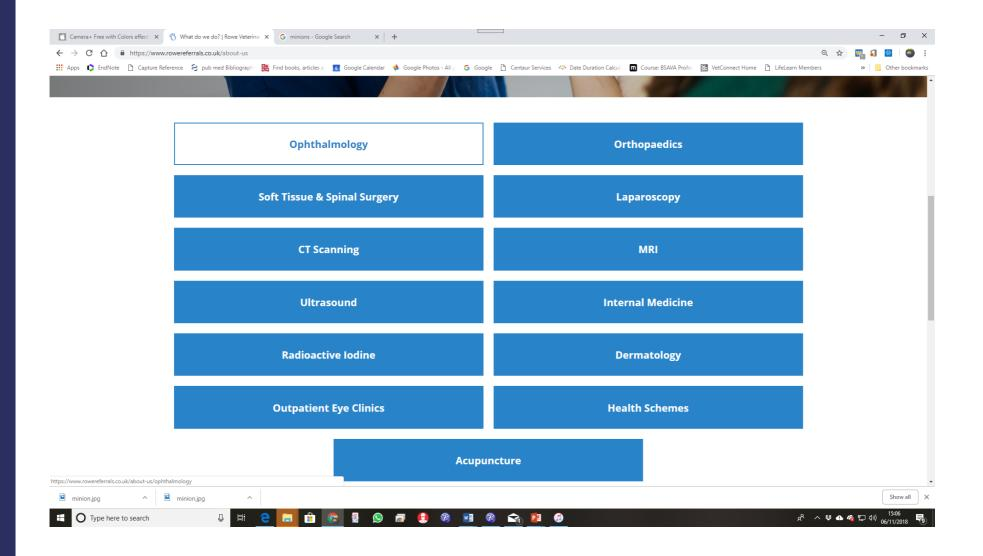















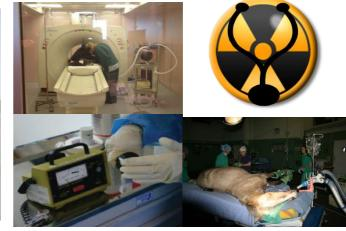

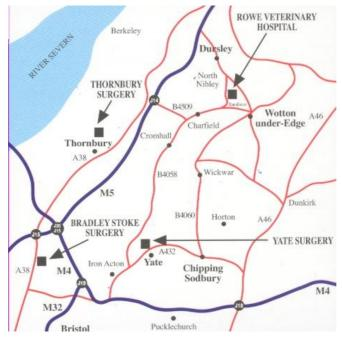

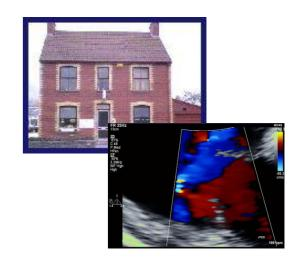

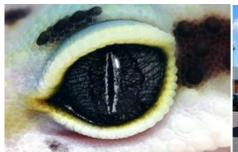





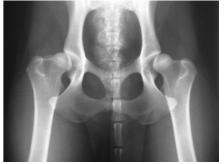



Radioactive Iodine Unit

Mr Ian Jennings

Mrs Liz Jennings

Ms Hilary Varlow

- 2 week stay
- Air conditioned / temperature controlled facilities
- Television for visual stimulation
- Audio tracks specially geared towards cats unique hearing range
- 24 hr surveillance



For more info:

www.RoweReferrals.co.uk 01453 843295 DD





High Field MRI Mr Ian Jennings Cert Vet VDI Based at our Wotton Hospital 1.5 Tessla High field scanner

Magnetic Resonance Imaging A further look inside your pet

CT Scanner

Based at our Bristol Hospital

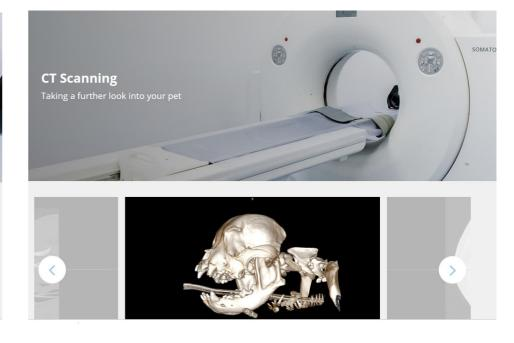

SOFT TISSUE & SPINAL SURGERY

Elisa Best: Referrals@rowevetgroup.com

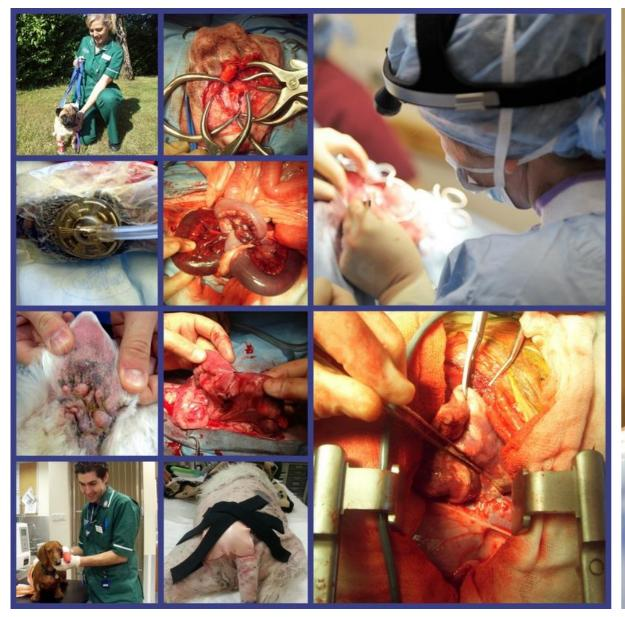

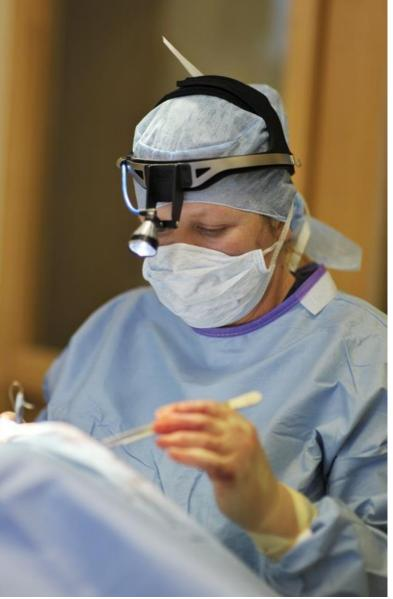

ORTHOPEDIC SURGERY

Mr Mark Owen:

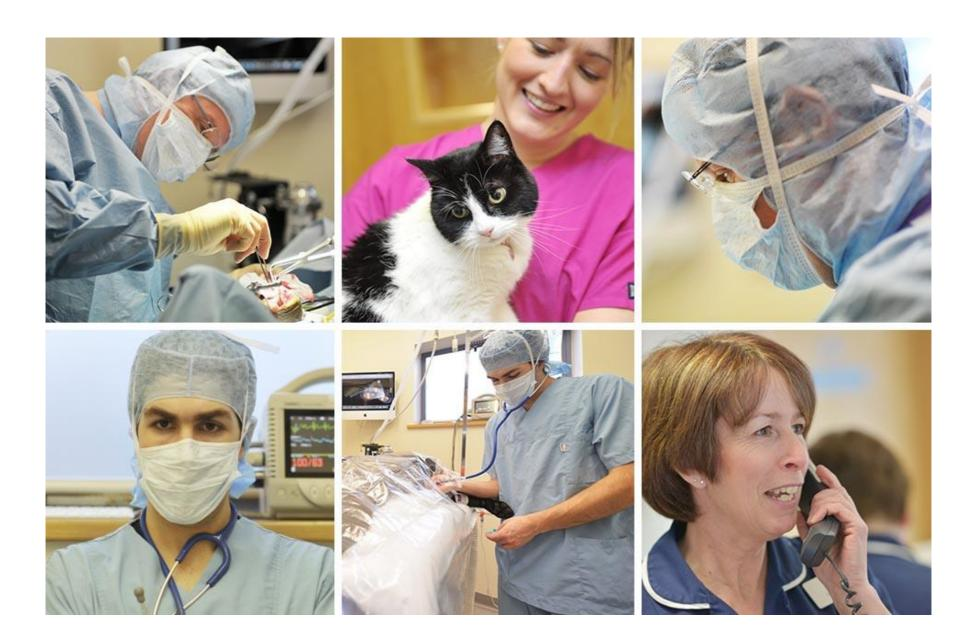



Dermatology

Peri Lau-Gillard *DrMedVet*CertVD DipECVD MRCVS

European Specialist in

Veterinary Dermatology

Ultrasound

Margaret Costello MVB, DVR, Dip.ECVDI, MRCVS. RCVS and European Specialist in Diagnostic Imaging



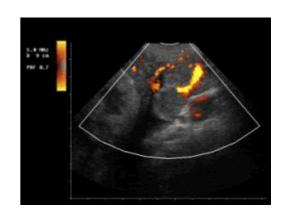





The Eye Clinic

Serving the South West, Wales

& beyond





David Nutbrown-Hughes BVSc CertVOphthal MRCVS



Hamish Cormie

BVMS CertVOphthal MRCVS
Veterinary
Ophthalmologist



Ines Freitas

MRCVS

Veterinary

Onlythalmologist



James Rushton

MS PhD MRCVS

Veterinary

Ophthalmologist



Judite Carvalho

DVM MRCVS

Veterinary Ophthalmology
Intern



Magda Huelle

CertVOphthal MRCVS

Veterinary

Ophthalmologist



Michaela Wegg

BVSc MRes MRCVS

Veterinary Ophthalmology
Intern



Thea Timotheou

MRCVS

Veterinary

Oohthalmologist



Tim Knott

BSc (Hons) BVSc
CertVOphthal MRCVS
Veterinary
Ophthalmologist





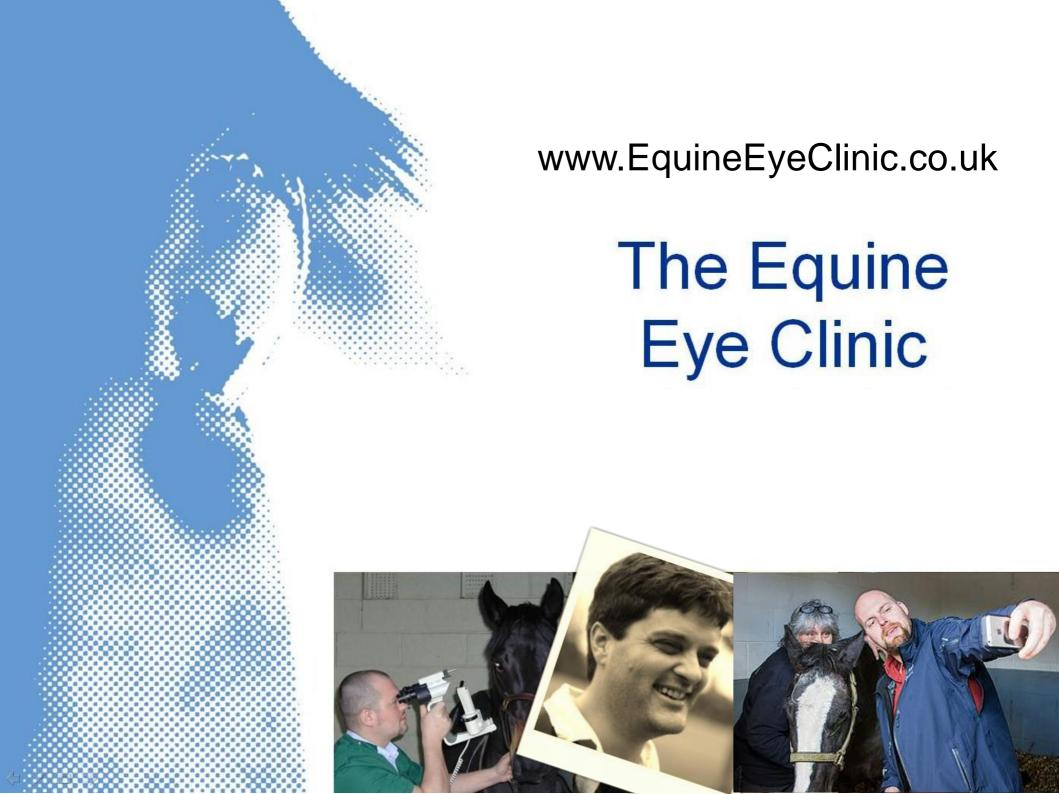



Eye Clinics

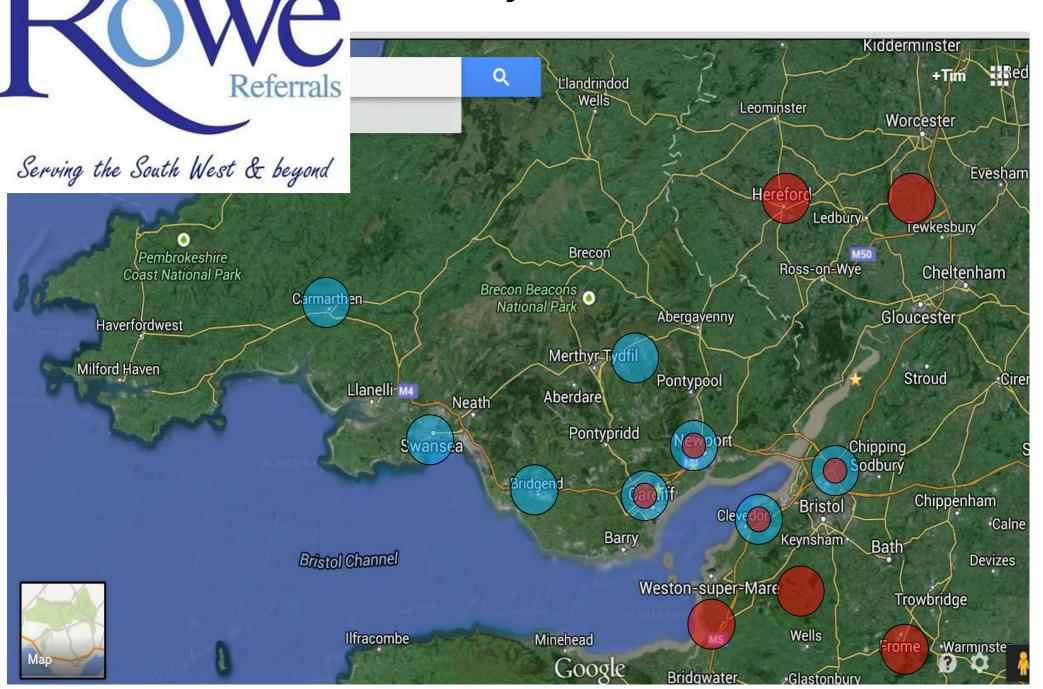

Visit the clinic





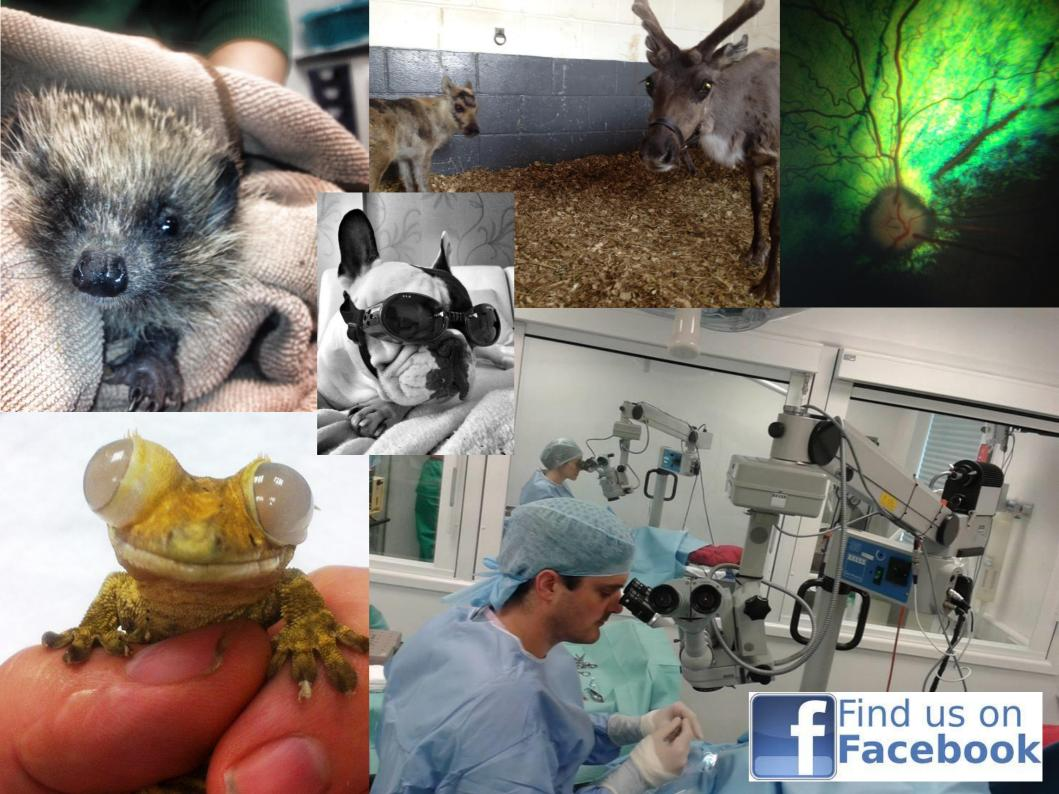



The Gift of Sight Fund

DOGS WHO BENEFITED FROM THE GIFT OF SIGHT FUND IN 2014

Each dog we help by giving them sight costs around £2,000 including all the eye drops etc - and all but two of the dogs below have had this done so although we have raised a wonderful amount this year as you can see it doesn't cover the amount the operations have cost. If you would like to help us give a dog the Gift of Sight please click the donation button above and write "THE GIFT OF SIGHT" where it says "enter description".



DOGS WHO BENEFITED FROM THE GIFT OF SIGHT FUND IN 2013



DOGS BENEFITTING FROM THE GIFT OF SIGHT FUND SINCE 2014

Each dog we help by giving them sight costs around £2,000 including all the eye drops etc. Below are some of the dogs able to have operations to restore their sight or have seen a specialist to ascertain if anything could be done. Although we raised a wonderful amount in as you can see it doesn't cover the amount the consultations and operations cost. If you would like to help us give a dog the Gift of Sight please click the donation button above and write "THE GIFT OF SIGHT" where it says "enter description".





Corneal Donor Scheme: Bow's story

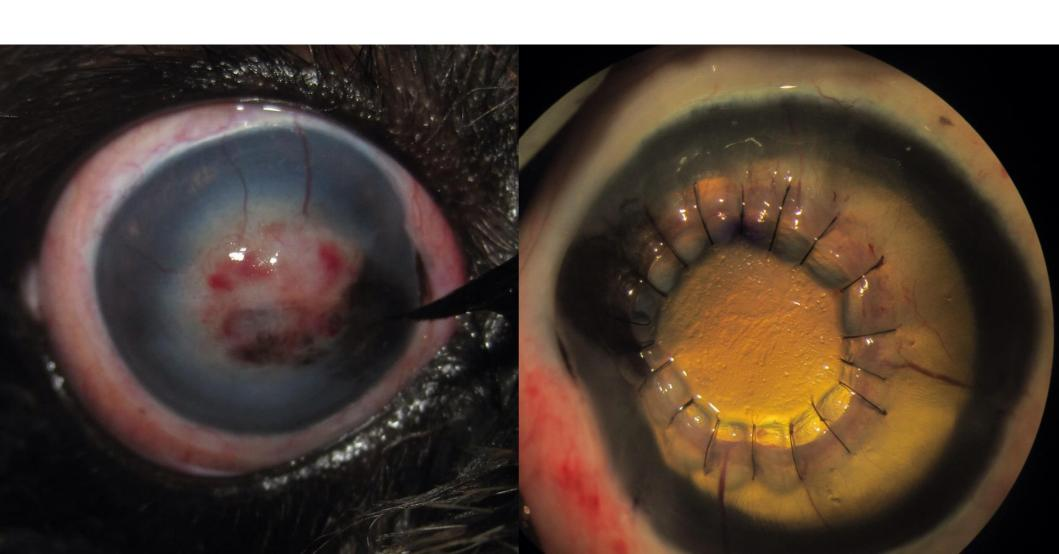



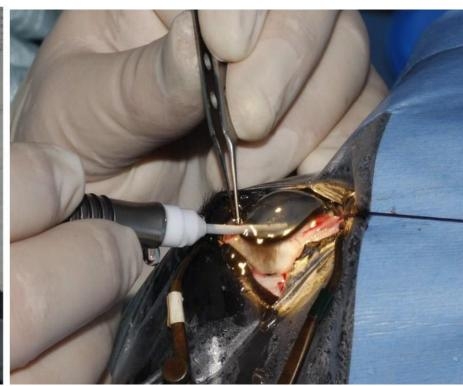



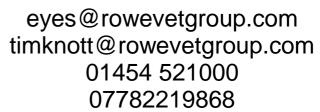



Meet our patients... Horses, alpacas & geese!

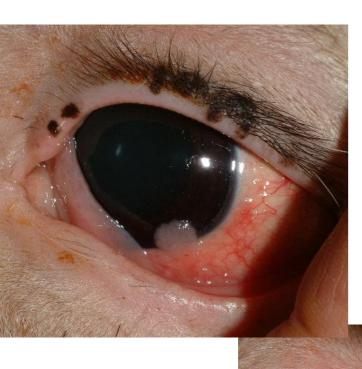

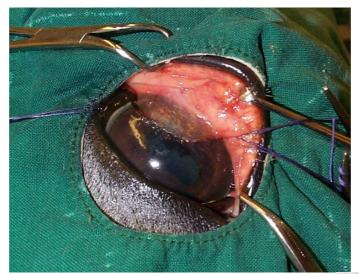

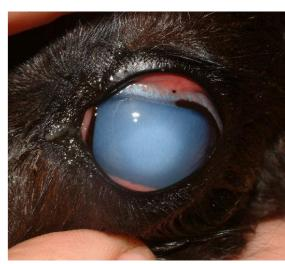

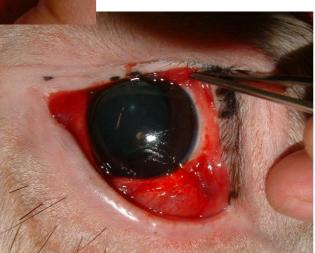



But mostly...





EXAMINING THE EYE

OPHTHALMOSCOPY

IMAGING THE EYE

LUNCH

MANAGING CORNEAL DISEASE

+/- RECOGNISING INTRAOCULAR DISEASE

Reasons to do an eye examination

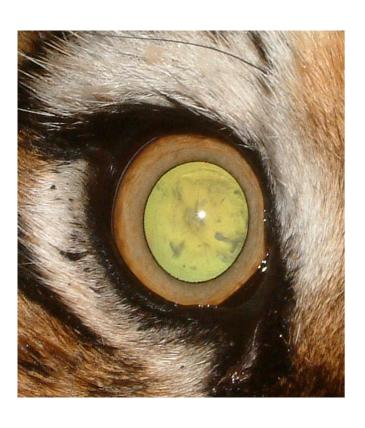

Systemic disease

Common

Unforgiving

Good owner compliance - Anthropomorphize!

Completes the examination

Marker for CNS dz

Systemic disease:

Direct visualization of vasculature

- retinal
- Sub conjunctival

Nervous tissue

- White
- Grey

Lymphoid

- Iris
- conjunctival

Vasculature Superficial Blood vessels

- Hypertension
- Anaemia
- Polycythemia
- Vasculitis
- Trauma
- Lipemia

Choroidal blood vessels

- Hypertension
- Chorioretintits

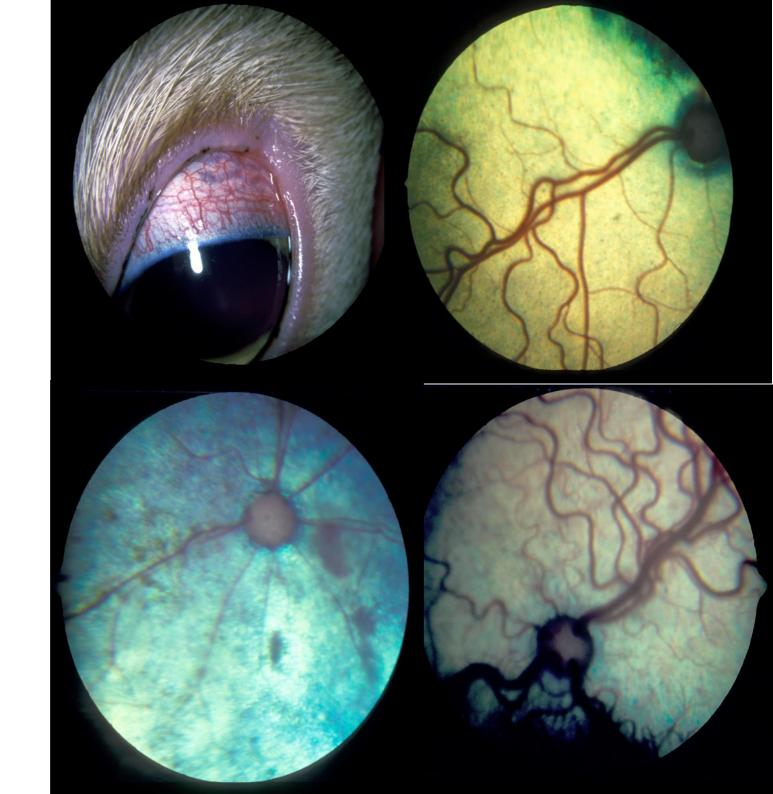

Vasculature Superficial Blood vessels

- Hypertension
- Anaemia
- Polycythemia
- Vasculitis
- Trauma
- Lipemia

Choroidal blood vessels

- Hypertension
- Chorioretintits

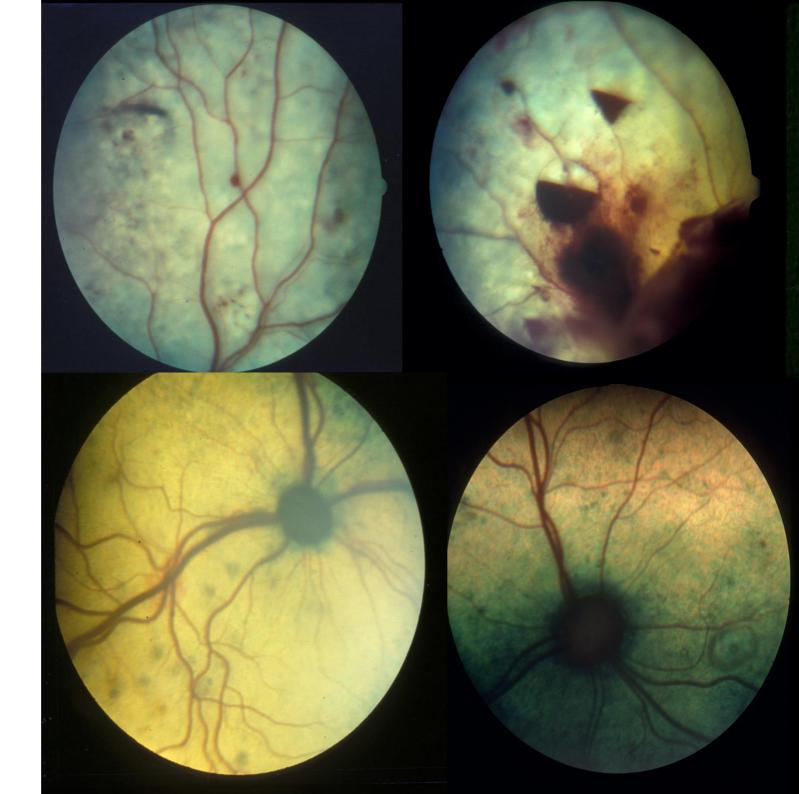

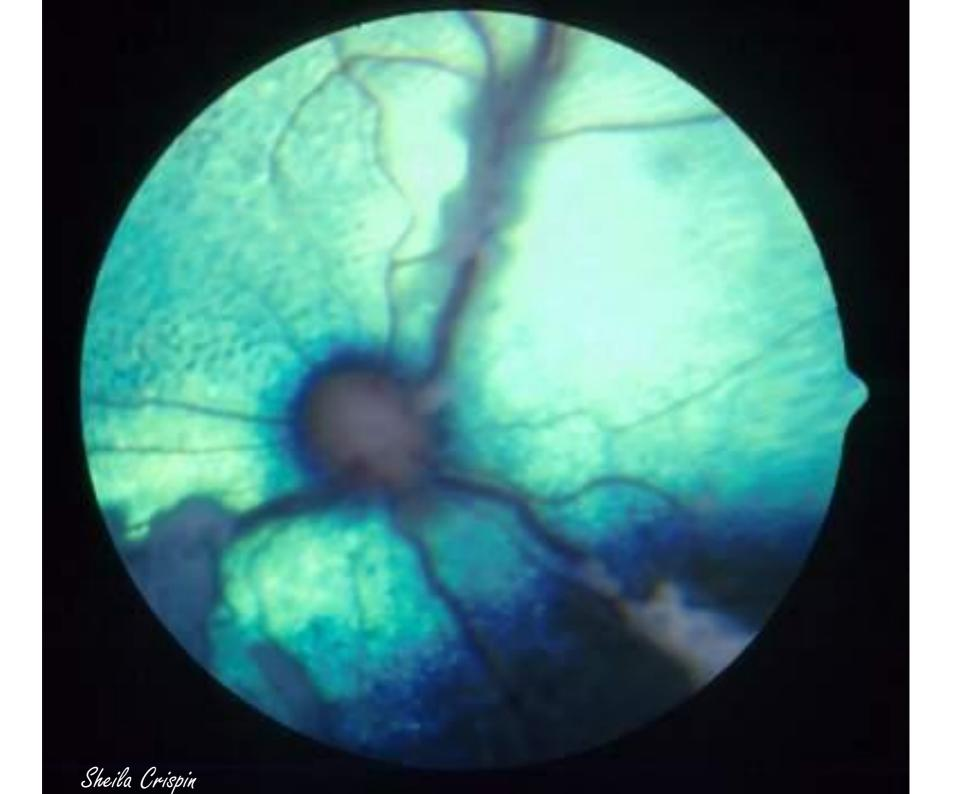

Where is the eye's lymph node?

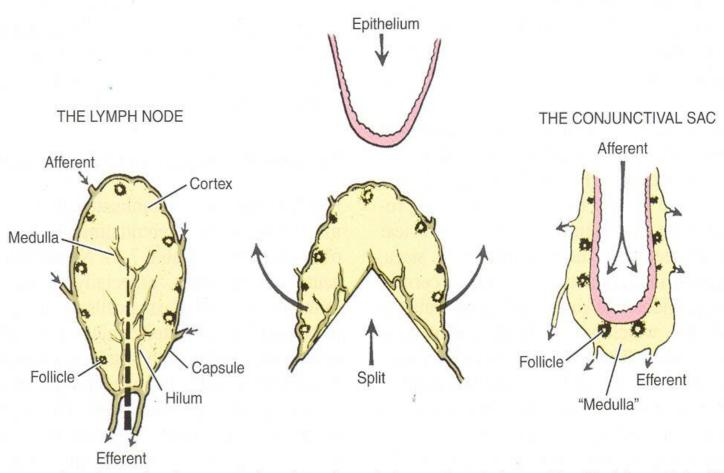

Figure 7-3. The relationship between a lymph node and the conjunctival sac. (Modified from Duke-Elder S [1965]: System of Ophthalmology, Vol 8, Part II. Henry Kimpton, London.)

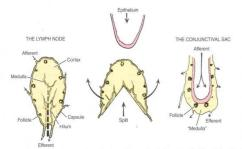

Figure 7-3. The relationship between a lymph node and the conjunctival sac. (Modified from Duke-Elder S [1965]: System of Ophthalmology, Vol 8, Part II. Henry Kimpton, London.)

Follicular conjunctival hyperplasiaChlamydophila(FHV)

- (allergy)

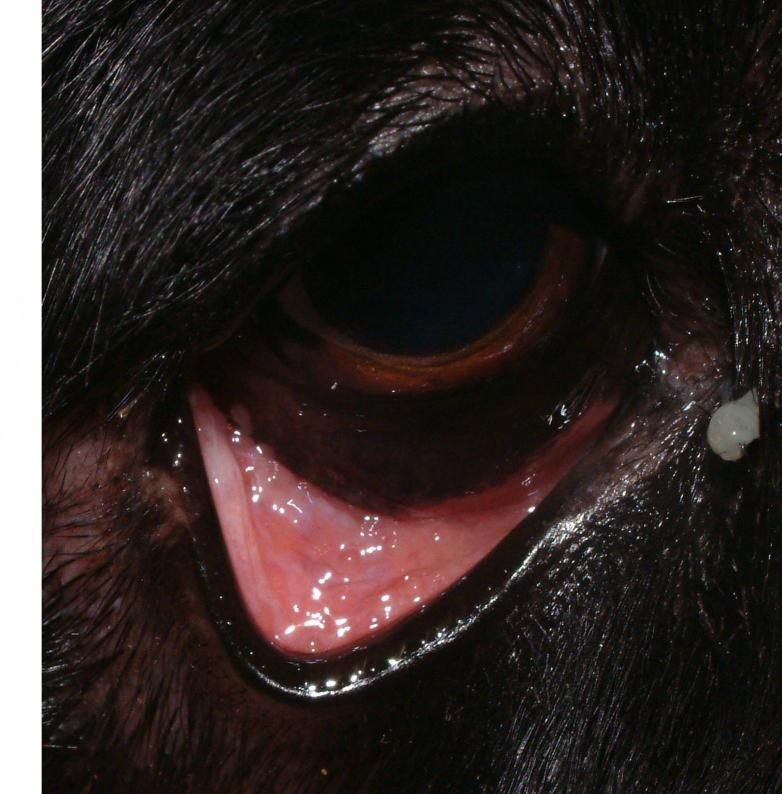

Veterinary Ophthalmology



Get an ophthalmoscope

Pen torch – always have one – think of it like your stethescope

Diagnostic lens (£25 from VSP – need no batteries!)

Ophthalmoscope

pen type £65-125

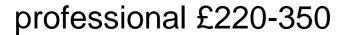

cheap combi sets from £45

cheap directs from £20

& practice

Every patient you examine should have it's eyes checked

You don't need equipment for the large part of the eye exam.

A pen torch alone fills in most of the remaining gaps

A diagnostic lens +/or a direct ophthalmoscope will fill in the final ones.



Charles Babbage



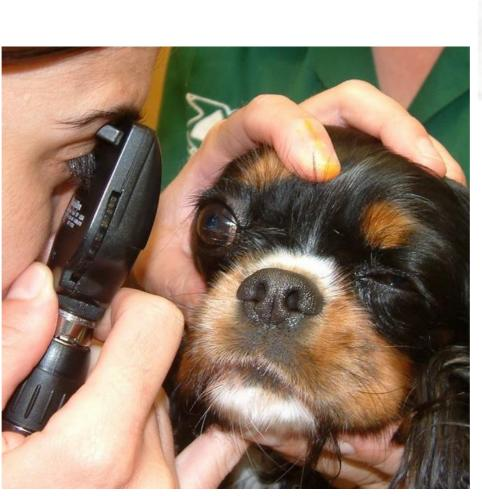

Smart phone www.theeyephone.com

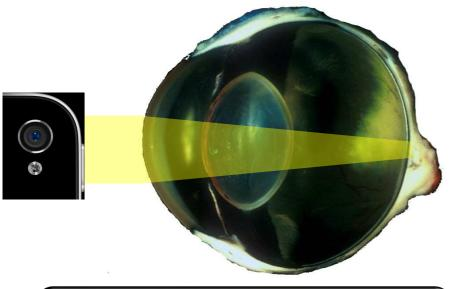

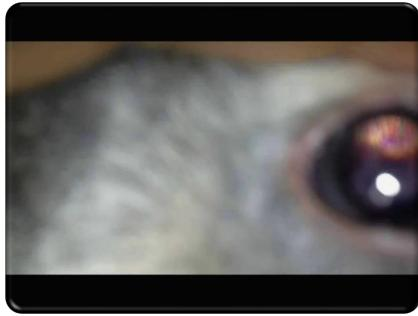

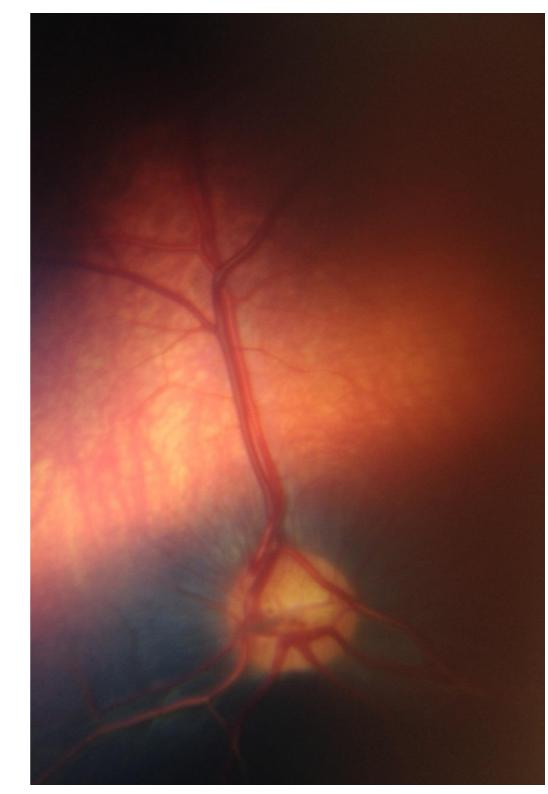

Veterinary Ophthalmology

Get a good book

BSAVA manual

Slatter's Fundamentals of Veterinary Ophthalmology



Ask for help

Come & see practice

Get a camera and learn how to use it.

eyes@rowevetgroup.com timknott@rowevetgroup.com 01454 521000 clinic number 0778 2219868









www.BrAVO.org.uk
Autumn meeting
Equine Ophthalmology
9-11 November



Aims for today

Examination of the eye

Practical approach to examining the ophthalmic patient.

Use distant direct ophthalmoscopy to find opacities in the visual axis.

Use Parallax & the "Search light" technique to localise lens lesions.

Use Close direct & indirect ophthalmoscopy to examine the retina.

Learn how to photograph intraocular structures.

Corneal disease

Understand how the cornea is put together.

Understand how corneal healing works.

Understand what causes non-healing ulcers.

Be able to recognise deep corneal ulcers and perforations.

Intraocular disease

Recognise uveitis, glaucoma & cataract

Please ask for help...

www.facebook.com/roweeyeclinic www.facebook.com/equineeyeclinic www.theeyephone.co.uk



eyes@rowevetgroup.com